Synovial Joint Structure



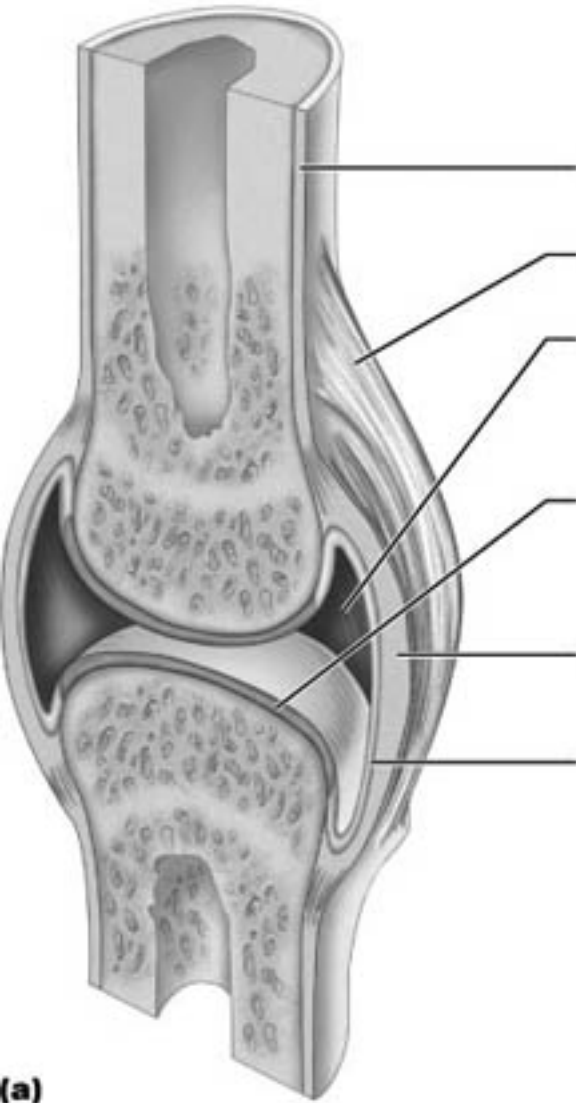

(a)

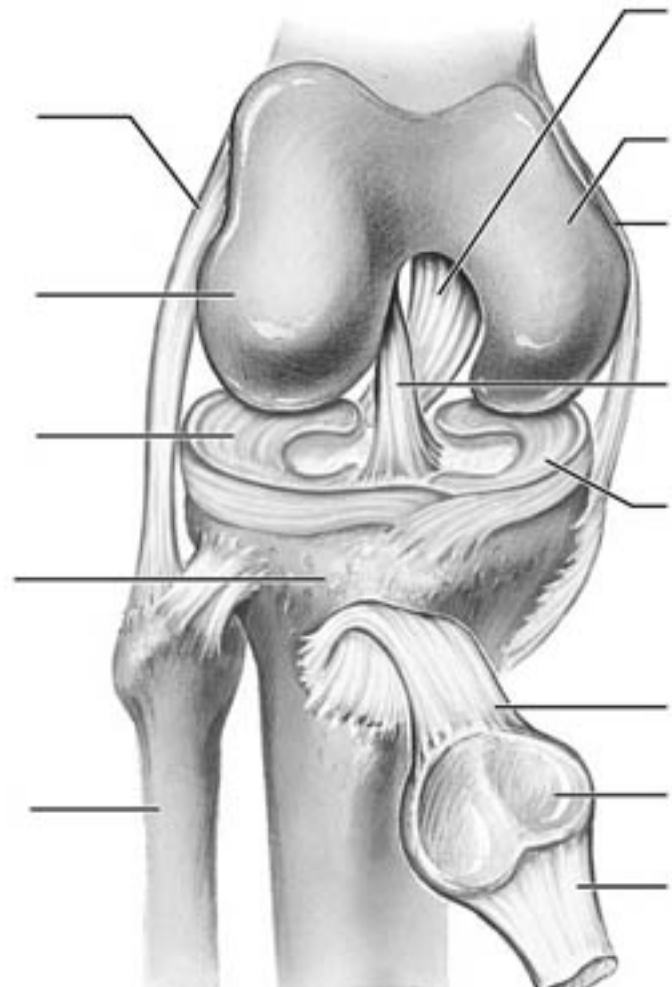

Hip and Shoulder Joints



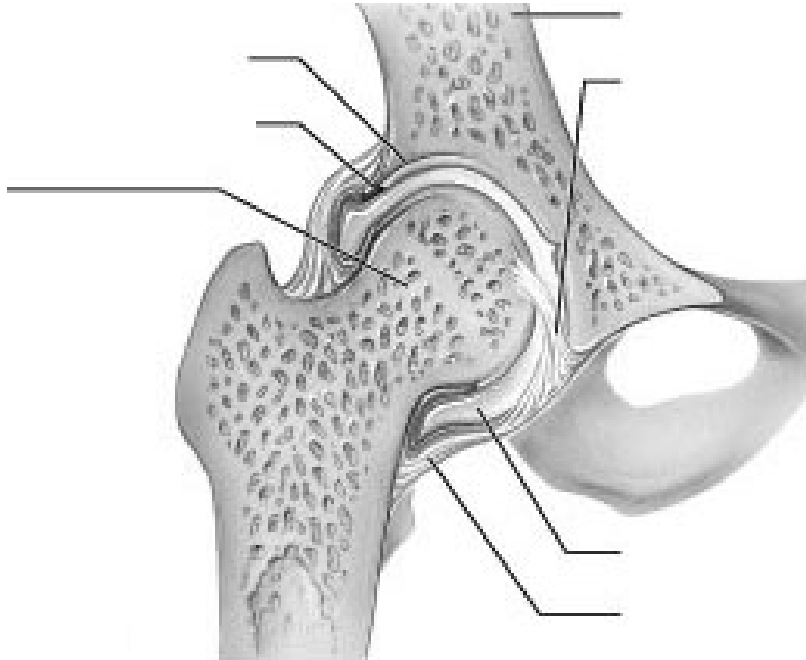

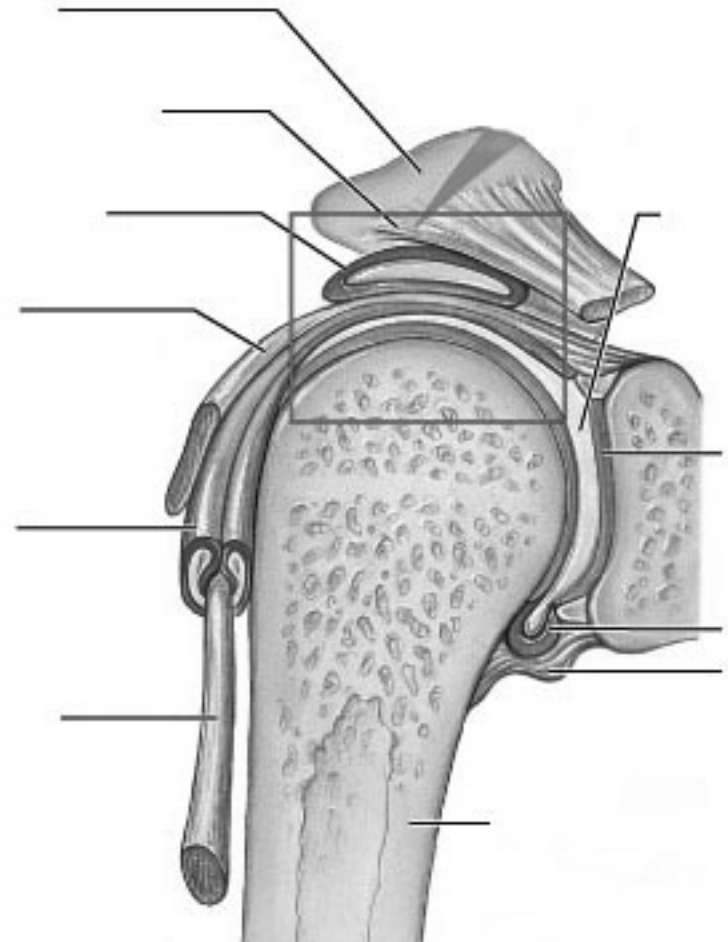

Glenohumeral Joint

Skeletal Muscle



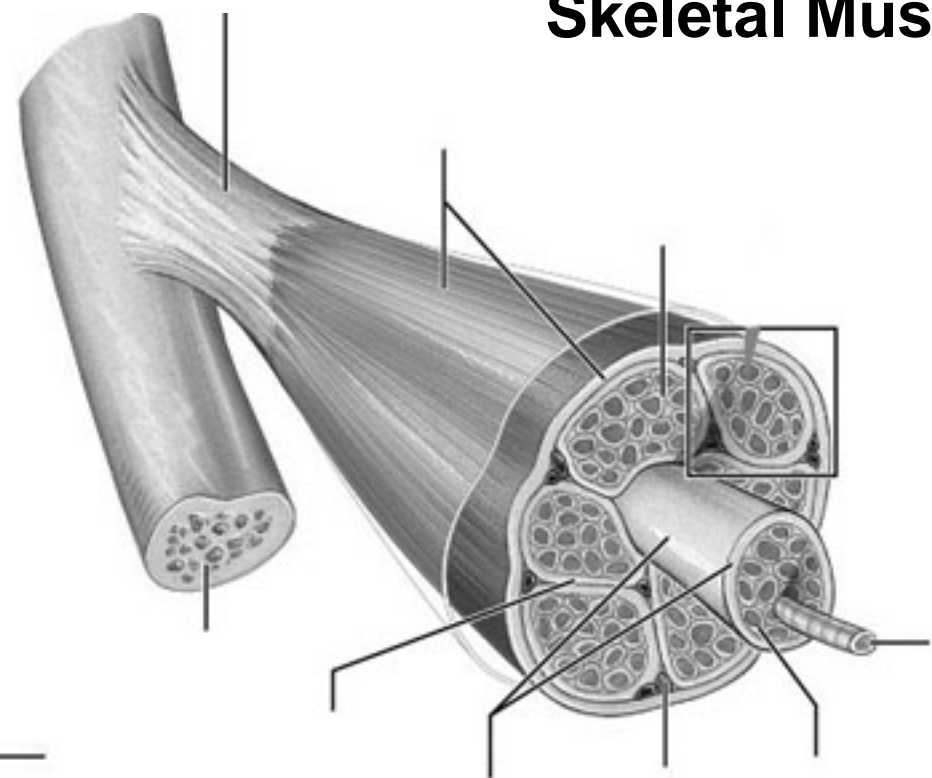

Muscle Fiber

